Annals of Medical & Surgical Case Reports

Image Article

Wasser G. Ann Med & Surg Case Rep: AMSCR-100096

Gangrene of the Big Toe

Wasser G*

Specialist in internal diseases, Henan University in Kaifeng, Germany

*Corresponding author: Gerd Wasser, Specialist in internal diseases, Henan University in Kaifeng, Germany, Tel. +49 2845 9 68 66; Email: wasserdr@web.de

Citation: Wasser G (2021) Gangrene of the Big Toe. Ann Med & Surg Case Rep: AMSCR-100096

Received date: 22 March, 2021; Accepted date: 05 April, 2021; Published date: 12 April, 2021

History

The patient attended me the day before scheduled surgery (resection of the forefoot). The diagnosis was only focusing on smoking habits without an angiogram, which about three month later showed no peripheral vascular disorder. Instead, the gangrene was contraception pill related. The treatment locally to force reduction of the inflammation and additionally systemically to support the healing progress by RBCs 'ATP delivering carelessly healed the gangrene up.

To learn the lesson

We are more lizard like than we expect. Abscess formation of the left axilla. Due to a abscess in an eccrine sweat gland the patient underwent surgery which left a children's' fist size hole. With the treatment mentioned above the wound primarily healed up within about three months.

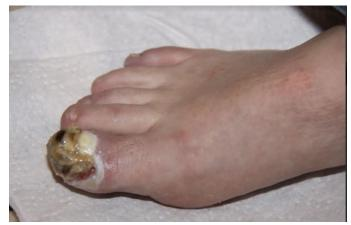

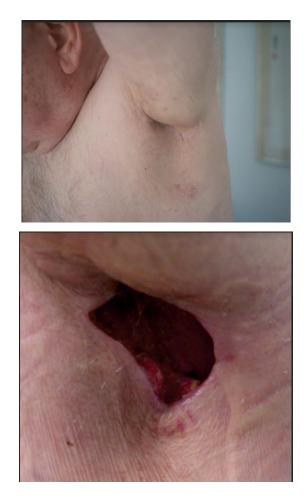

Citation: Wasser G (2021) Gangrene of the Big Toe. Ann Med & Surg Case Rep: AMSCR-100096



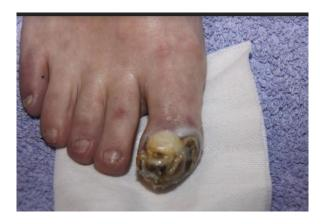

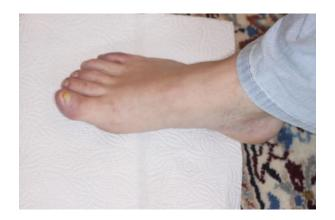

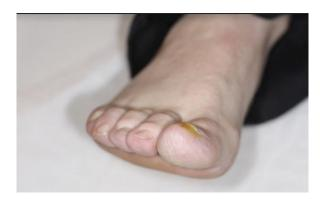

Citation: Wasser G (2021) Gangrene of the Big Toe. Ann Med & Surg Case Rep: AMSCR-100096

